

# Spontaneous neonatal humeral artery thromboembolism: a case report

Joana Faustino <sup>1</sup>, Ana Araújo Carvalho <sup>1</sup>, Sara Tavares Ferreira,<sup>1</sup>  
Paula Kjollerström<sup>2</sup>

<sup>1</sup>Pediatrics Department, Hospital Dona Estefânia, CHULC, Lisboa, Portugal

<sup>2</sup>Pediatric Haematology Unit, Hospital Dona Estefânia, CHULC, Lisbon, Portugal

## Correspondence to

Dr Joana Faustino;  
joanamotafaustino@gmail.com

Accepted 16 February 2021

## DESCRIPTION

Neonatal spontaneous arterial thromboembolism is uncommon and therefore data on risk factors, diagnostic strategies, therapeutic interventions and follow-up are scarce.<sup>1,2</sup> Increased risk of thromboembolic events occurs in the neonatal period both due to maternal risk factors and relative immaturity of the neonatal haemostatic system.<sup>1,3</sup> Most common maternal risk factors are advanced maternal age, obesity, infections, pre-eclampsia, hypertension, caesarean section, decreased fetal movements, oligohydramnios, induction with prolonged labour, lupus or diabetes.<sup>1</sup> Treatment and follow-up in a tertiary reference centre is recommended, because it seems to be associated with high mortality and morbidity.<sup>1</sup>

A male neonate was born at 38 weeks gestational age from a previously healthy 33-year-old mother with a body mass index of 24 kg/m<sup>2</sup>. Pregnancy was complicated by third-trimester gestational diabetes, which required treatment with metformin.

Eutocic delivery occurred at a level II perinatal hospital, after 12 hours of labour. No sign of maternal infection was detected.

The newborn weighed 3195 g and had an APGAR index of 9 at the first minute and 10 at the fifth minute. He presented at birth with right upper limb cyanosis, pale hand (figure 1), non-palpable pulse and unmeasurable peripheral oxygen saturation. An arterial thrombotic event was suspected, and the neonate was transferred to a level III paediatric centre, where anticoagulation was initially started with unfractionated heparin, followed by low molecular weight heparin (LMWH) adjusted to anti-factor Xa levels.



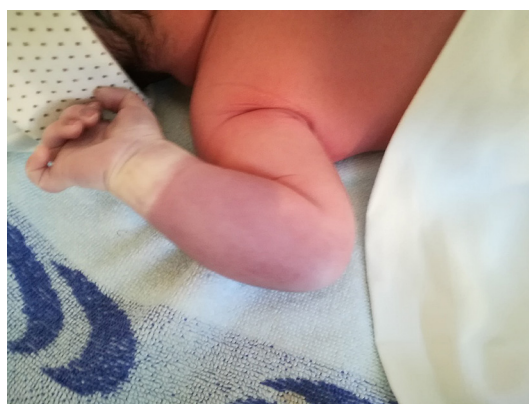

**Figure 1** Right upper limb cyanosis, pale hand, non-palpable pulse and unmeasurable peripheral oxygen saturation.



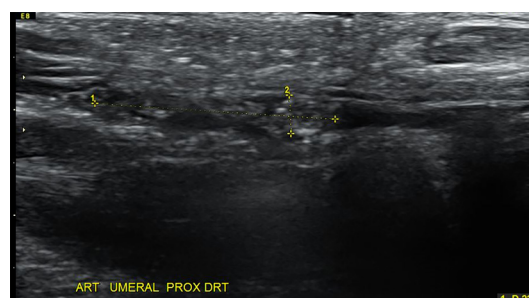

**Figure 2** An echogenic thrombus with 22 mm×3 mm in the deep humeral artery.

Blood tests at 24 hours of life were normal, with haemoglobin 196 g/L, haematocrit 54.5% and platelets  $213 \times 10^9/L$ . Doppler sonography revealed normal flow in the right arm arteries down to the elbow, an echogenic thrombus with 22 mm×3 mm in the deep humeral artery and absent arterial flow downstream (figure 2). At third postnatal day, the patient developed fever and early-onset neonatal sepsis was suspected with C protein reaction of 50 mg/L (reference <5 mg/L), thrombocytopenia  $50 \times 10^9/L$  (reference 200–250  $\times 10^9/L$ ). LMWH was maintained and therapy with ampicillin, gentamicin and flucloxacillin was started, with no adverse events. Blood culture was negative. There was a progressive normalisation of clinical and imaging features in the upper limb.

After discharge, the infant was kept on LMWH for 4 months with complete resolution on follow-up evaluation and harmonious growth of upper limbs.

Screening for hereditary thrombophilias and inherited thrombophilia (antithrombin 3, protein C and S deficiencies, or factor V Leiden or prothrombin G20210A mutations) was excluded.

## Learning points

- ▶ Thromboembolic events associated with vascular catheterisation are frequently reported, but few spontaneous neonatal thromboembolism cases have been published.
- ▶ Anticoagulation is the usual therapeutic approach for occlusive thrombi in the neonate. Low molecular weight heparin was preferred to unfractionated heparin due to lower haemorrhagic risk and dose adjusted according to anti-factor Xa levels.
- ▶ Doppler sonography was useful for the diagnosis and therapeutic follow-up.



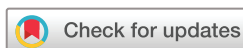

© BMJ Publishing Group Limited 2021. No commercial re-use. See rights and permissions. Published by BMJ.

**To cite:** Faustino J, Carvalho AA, Ferreira ST, et al. *BMJ Case Rep* 2021;**14**:e240373. doi:10.1136/bcr-2020-240373

Screening for cardiac or brain anomalies (low cardiac output, cord abnormalities, patent ductus arteriosus) was negative.

Other maternal risk factors, like hypertension and lupus/antiphospholipid syndrome, were excluded.

**Contributors** JF and AIC were responsible for the patient's daily observation. STF was the attending physician responsible for the patient's clinical and therapeutic orientation, namely, during sepsis. PK was the haematologist responsible for the diagnosis and follow-up after the patient's discharge.

**Funding** The authors have not declared a specific grant for this research from any funding agency in the public, commercial or not-for-profit sectors.

**Competing interests** None declared.

**Patient consent for publication** Parental/guardian consent obtained.

**Provenance and peer review** Not commissioned; externally peer reviewed.

#### ORCID iDs

Joana Faustino <http://orcid.org/0000-0003-4015-5624>

Ana Araújo Carvalho <http://orcid.org/0000-0002-0280-047X>

#### REFERENCES

- 1 Rashish G, Paes BA, Nagel K, *et al*. Spontaneous neonatal arterial thromboembolism: infants at risk, diagnosis, treatment, and outcomes. *Blood Coagul Fibrinolysis* 2013;24:787–97.
- 2 Aslam M, Guglietti D, Hansen AR. Neonatal arterial thrombosis at birth: case report and literature review. *Am J Perinatol* 2008;25:347–52.
- 3 Ade-Ajayi N, Hall NJ, Liesner R, *et al*. Acute neonatal arterial occlusion: is thrombolysis safe and effective? *J Pediatr Surg* 2008;43:1827–32.

Copyright 2021 BMJ Publishing Group. All rights reserved. For permission to reuse any of this content visit <https://www.bmj.com/company/products-services/rights-and-licensing/permissions/>  
BMJ Case Report Fellows may re-use this article for personal use and teaching without any further permission.

Become a Fellow of BMJ Case Reports today and you can:

- ▶ Submit as many cases as you like
- ▶ Enjoy fast sympathetic peer review and rapid publication of accepted articles
- ▶ Access all the published articles
- ▶ Re-use any of the published material for personal use and teaching without further permission

#### Customer Service

If you have any further queries about your subscription, please contact our customer services team on +44 (0) 207111 1105 or via email at [support@bmj.com](mailto:support@bmj.com).

Visit [casereports.bmj.com](http://casereports.bmj.com) for more articles like this and to become a Fellow