

Primary HIV infection in a Crohn's disease patient receiving infliximab maintenance therapy

Tumor necrosis factor α (TNF α) plays a complex and even paradoxical role in the natural history of HIV infection. Serum levels of this cytokine are elevated prematurely after the acquisition of the virus and can exert a protective function, as it was shown to inhibit HIV-1 entry into primary macrophages *in vitro* [1]. Conversely, TNF α itself and HIV-1 proteins, which mimic TNF α signaling, have been reported to activate nuclear factor kappa B, thus stimulating viral replication and persistence [2,3]. Furthermore, TNF α -blocking agents are associated with an increased susceptibility to infectious complications, underlying the intimate involvement of this cytokine in the response to intracellular pathogens [4]. Hence, concerns arose regarding the use of those drugs in already immunocompromised patients, such as HIV-infected ones. Primary HIV infection during anti-TNF α therapy, which could influence therapeutic decisions and constitute a challenge in the management of such patient, was not addressed before in the literature.

A 16-year-old woman who was diagnosed with colonic and complex perianal Crohn's disease started infliximab (IFX) in 2008 (5 mg/kg, at 0, 2, and 6 weeks, followed by maintenance infusions every 8 weeks). Screening exams prior to anti-TNF α initiation, including HIV testing, were unremarkable. In July 2015, being in clinical remission for 1 year, she presented with a 24-h history of a nonpruriginous skin rash and fever, denying any gastrointestinal symptoms. She recalled unprotected intercourse during the last few weeks with a partner who had a recent diagnosis of urethritis. Laboratory studies demonstrated lymphopenia and a positive p24 antigen, with an undetectable anti-HIV 1/2 antibody. Further evaluation, performed 2 weeks later, confirmed HIV-1 seroconversion by Western blot, also showing a viral load of 74,941 copies/ml (4.87 log) and a CD4 $^{+}$ T-cell count of 899 cells/ μ l. After careful consideration of benefits and risks, it was decided to start HAART with Emtricitabine/Tenofovir disoproxil fumarate (200 and

245 mg) and Darunavir/ritonavir (800 and 100 mg) and to maintain IFX maintenance therapy. Currently, with a follow-up of 18 months, no other complications were documented. CD4 $^{+}$ T-cell levels remained stable and above 1,000 cells/ μ l throughout this period, having achieved an undetectable viral load (Fig. 1a,b). Regarding Crohn's disease, the patient maintained clinical and endoscopic remission without any IFX-related adverse events.

In a review of the literature, we identified 29 case reports of HIV-positive patients who received TNF α antagonists in the clinical practice [5–7]. Noteworthy, the vast majority of those study participants (86%) were also under HAART. In all cases, HIV infection preceded biological therapy initiation. Infectious complications were reported in five patients: a diagnosis of pulmonary and nodal tuberculosis; a facial abscess resolved with antibiotics; multiple bacterial infections culminating in sepsis and death; the development of septic shock a few weeks after influenza vaccination; and the occurrence of a *Listeria monocytogenes* meningitis. Remarkably, four of those five study participants had CD4 $^{+}$ T-cell counts below 500 cells/ μ l, one of them – the patient who died from sepsis – having only 20 cells/ μ l. In a patient like ours, who had an extensive Crohn's disease and several predictive factors for relapse [8], stopping anti-TNF α treatment could have been deleterious. Additionally, anti-TNF α monoclonal antibodies induce leukocyte apoptosis in the intestinal lamina propria, especially of CD4 $^{+}$ cells, which is one of the key mechanisms for the resolution of the inflammatory infiltrate and prevention of chronicity [4]. Data regarding a possible association between anti-TNF α therapy and variations in peripheral CD4 $^{+}$ T-cell counts are conflicting [9–12]. In our case, it was possible to verify that, after an initial rise, the absolute levels of CD4 $^{+}$ T cells stabilized above 1000 cells/ μ l, denoting small variations between measurements performed before and following drug's infusions (Fig. 1a,b). In fact, in patients who experienced resumption

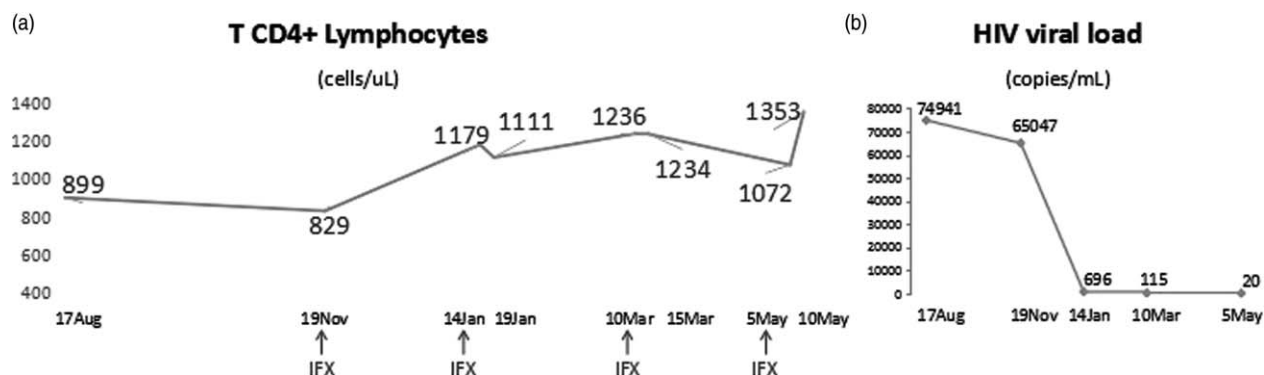

Fig. 1. Evolution of CD4 $^{+}$ T-cell counts (a) and viral load (b) after IFX initiation. Arrows identify the timing of IFX administration. IFX, infliximab.

of HIV replication after HAART discontinuation, an increase in TNF α circulating levels was observed, which was shown to correlate with the degree of CD4⁺ T-cell decline [13]. Based on the results from this randomized, controlled trial, we may hypothesize that TNF α blockage may have contributed to attenuate CD4⁺ T-cell loss following HIV infection, allowing the maintenance of high cell counts even before HAART initiation.

Taking this into account, one can propose that TNF α inhibition may be well tolerated in patients who remain with high CD4⁺ levels, such as the one we presented. With this purpose, early HAART should be considered in study participants with HIV who may require those agents in a near future. Accordingly, in some HIV patients with long-term remission of inflammatory bowel disease, the degree of immunosuppression may play a role in the decision of maintaining or stopping the treatment. In the case described, the clinical presentation of primary HIV infection and the course of the disease were not more severe despite TNF α suppression. Our report suggests that maintaining IFX treatment, when HAART is applied and under close monitoring, may be effective and well tolerated in patients presenting with acute HIV infection.

Acknowledgements

All authors have contributed to the literature review. C.B. prepared the manuscript; P.R., D.C., J.S., and J.R. revised the manuscript.

Conflicts of interest

There are no conflicts of interest.

Carlos Bernardes, Pedro Russo, Diana Carvalho, Joana Saiote and Jaime Ramos, Centro Hospitalar de Lisboa Central, Lisbon, Portugal.

Correspondence to Carlos Bernardes, MD, Rua Alfredo Inácio Ramos da Silva, 28, 3^oE. 2730–203 Barcarena, Portugal.

Tel: +351912973238;

e-mail: carlosfbernardes@gmail.com

Received: 31 July 2017; revised: 31 August 2017; accepted: 19 September 2017.

References

1. Herbein G, Montaner L, Gordon S. **Tumor necrosis factor alpha inhibits entry of human immunodeficiency virus type 1 into primary human macrophages: a selective role for the 75-kilodalton receptor.** *J Virol* 1996; **70**:7388–7397.
2. Duh EJ, Maury WJ, Folks TM, Fauci AS, Rabson AB. **Tumor necrosis factor α activates human immunodeficiency virus type 1 through induction of nuclear factor binding to the NF-kappa B sites in the long terminal repeat.** *Proc Natl Acad Sci USA* 1989; **86**:5974–5978.
3. Kumar A, Abbas W, Herbein G. **TNF and TNF receptor superfamily members in HIV infection: new cellular targets for therapy?** *Mediators Inflamm* 2013; **2013**:484378.
4. Minozzi S, Bonovas S, Lytras T, Pecoraro V, González-Lorenzo M, Bastiampillai AJ, et al. **Risk of infections using anti-TNF agents in rheumatoid arthritis, psoriatic arthritis, and ankylosing spondylitis: a systematic review and meta-analysis.** *Expert Opin Drug Saf* 2016; **15** (Sup1):11–34.
5. Gallitano SM, McDermott L, Brar K, Lowenstein E. **Use of tumor necrosis factor (TNF) inhibitors in patients with HIV/AIDS.** *J Am Acad Dermatol* 2016; **74**:974–980.
6. Habib SF, Hasan MZ, Salam I. **Infliximab therapy for HIV positive Crohn's disease: a case report.** *J Crohns Colitis* 2009; **3**:302–304.
7. Abreu C, Magro F, Vilas-Boas F, Lopes S, Macedo G, Sarmiento A. **Listeria infection in patients on anti-TNF treatment: report of two cases and review of the literature.** *J Crohns Colitis* 2013; **7**:175–182.
8. Torres J, Boyapati RK, Kennedy NA, Louis E, Colombel JF, Satsangi J. **Systematic review of effects of withdrawal of immunomodulators or biologic agents from patients with inflammatory bowel disease.** *Gastroenterol* 2015; **149**:1716–1730.
9. Walker RE, Spooner KM, Kelly G, McCloskey RV, Woody JN, Falloon J, et al. **Inhibition of immunoreactive tumor necrosis factor-alpha by a chimeric antibody in patients infected with human immunodeficiency virus type 1.** *J Infect Dis* 1996; **174**:63–68.
10. Sha BE, Valdez H, Gelman RS, Landay AL, Agosti J, Mitsuyasu R, et al. **Effect of etanercept (Enbrel) on interleukin 6, tumor necrosis factor alpha, and markers of immune activation in HIV-infected subjects receiving interleukin 2.** *AIDS Res Hum Retroviruses* 2002; **18**:661–665.
11. Wallis RS, Kyambadde P, Johnson JL, Horter L, Kittle R, Pohle M, et al. **A study of the safety, immunology, virology, and microbiology of adjunctive etanercept in HIV-1-associated tuberculosis.** *AIDS* 2004; **18**:257–264.
12. Wachi K, Prasertsuntarasai T, Kishimoto M, Uramoto K. **T-cell lymphopenia associated with infliximab and cyclophosphamide.** *Am J Med Sci* 2005; **330**:48–51.
13. Cozzi-Lepri A, French MA, Baxter J, Okhuysen P, Plana M, Neuhaus J, et al., INSIGHT SMART study group. **Resumption of HIV replication is associated with monocyte/macrophage derived cytokine and chemokine changes: results from a large international clinical trial.** *AIDS* 2011; **25**:1207–1217.

DOI:10.1097/QAD.0000000000001670